

Variability of the azygos vein system in human foetuses

Elżbieta Krakowiak-Sarnowska¹, Marcin Wiśniewski¹, Michał Szpinda¹, Helena Krakowiak²

¹Department of Normal Anatomy, Ludwik Rydygier Medical University, Bydgoszcz, Poland ²Department of Anthropology, Ludwik Rydygier Medical University, Bydgoszcz, Poland

[Received 28 May 2003; Revised 14 July 2003; Accepted 21 July 2003]

The aim of the study was to examine the variability of the azygos vein system and to determine the location of the veins with reference to the vertebral midline and the skeletopy of their termination. The research material consisted of 32 human foetuses (14 male, 18 female) from 21st to 24th week of intrauterine life, fixed in 10% neutral formalin solution. Conventional anatomical — radiographic methods were used. 5 different configurations of the azygos vein system were found. In the 1st configuration there were 3 azygos veins, with both the left side veins, the hemiazygos vein (HV) and the hemiazygos accessory vein (HAV), joining the azygos vein (AV) separately. In the 2nd configuration the HV and the HAV were joined to the AV together. In the 3rd configuration the HAV was missing, and the 4th to 8th left intercostal veins were joined to the AV separately. In the 4th configuration the HV was missing. In the 5th configuration there was the AV only, which coursed along the vertebral midline. In these 4 configurations (1–4) the AV was located on the right side (90.6%) and in the 5th configuration the AV was located in the vertebral midline. The termination of the AV projected mostly on Th₄ (81.25%). The junction of the HV and the AV was found the most frequently at Th_{g} (35.7%), and the junction of the HAV and AV most frequently at Th_{τ} (41.6%).

key words: azygos vein, hemiazygos vein, hemiazygos accessory vein, human configuration, foetuses

INTRODUCTION

The azygos vein system develops on the basis of multiple transformation of the subcardinal veins, which causes its great variability, especially on the left side [4, 6]. Azygos veins are important cavo-caval and porto-caval junctions, thus forming collateral circulation in caval vein occlusion and in portal hypertension [1].

The aim of the study was to examine the variability of the azygos vein system and to determine the location of the veins with reference to the vertebral midline and skeletopy of their termination.

MATERIAL AND METHODS

The research material consisted of 32 human foetuses from the collection of the Department of Normal Anatomy. The foetuses, 14 male and 18 female and from 21st to 24th week of intrauterine life, were fixed in 10% neutral formalin solution. In this research conventional anatomical — radiographic methods were used. After cutting the sternum in midline and pulling the ribs aside, the chest organs were removed and the azygos vein system prepared. Photographic documentation in situ was performed with a Nikon Coolpix Digital Camera. After marking

Address for correspondence: Elżbieta Krakowiak-Sarnowska, Department of Normal Anatomy, Ludwik Rydygier Medical University, ul. Karłowicza 24, 85–092 Bydgoszcz, Poland, tel: +48 52 585 37 05, fax: +48 52 585 37 53, e-mail: kizanat@amb.bydgoszcz.pl

the termination of the 3 veins, P-A radiograms of this vascular area were made with Unipan 401 apparatus.

RESULTS

Configurations

5 different configurations of the azygos vein system were found in the material studied. In the 1st configuration (65.6%) there were 3 veins, both of those on the left, the hemiazygos vein (HV) and the hemiazygos accessory vein (HAV), joining the azygos vein (AV) separately (Fig. 1). The remaining 4 configuration views were observed with a different frequency. In the 2^{nd} configuration (6.25%) the HV and the HAV were joined to the AV together (Fig. 2). In the 3rd configuration (12.5%) the HAV was missing (Fig. 3), and 4th to 8th left intercostals veins were joined to the AV separately. In the 4th configuration (6.25%) the HV was missing (Fig. 4). In the 5th configuration (9.4%) there was only the AV, which coursed along the vertebral midline (Fig. 5), and the posterior intercostals veins from both sides were attached to the AV.

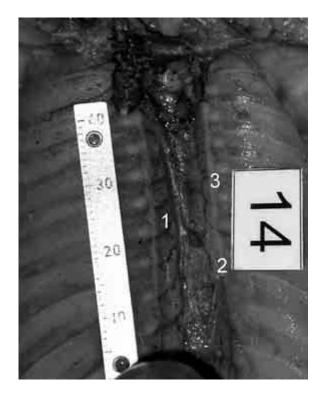

Figure 2. 2nd configuration of the azygos vein system; 1 — AV, 2 — HV, 3 — HAV.

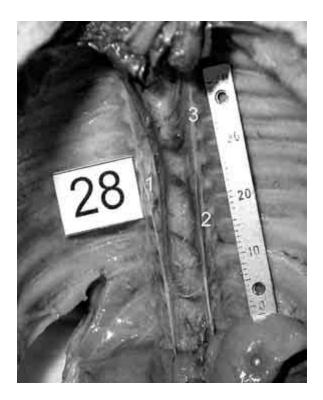

Figure 1. 1^{st} configuration of the azygos vein system; 1 — AV, 2 — HV, 3 — HAV.

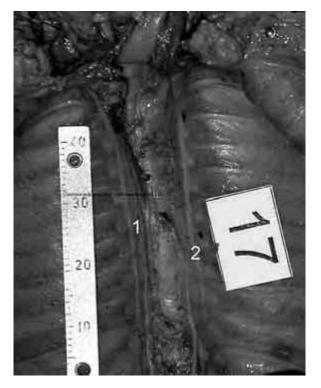

Figure 3. $3^{\rm rd}$ configuration of the azygos vein system; 1 — AV, 2 — HV.

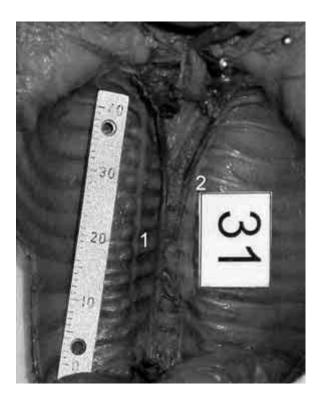

Figure 4. $4^{\rm th}$ configuration of the azygos vein system; 1 — AV, 2 — HAV.

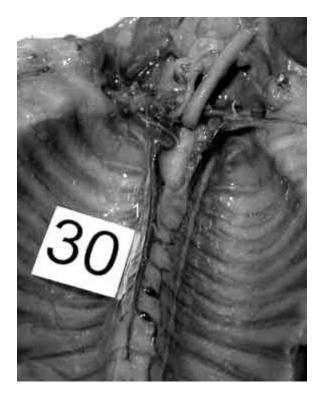

Figure 5. 5th configuration of the azygos vein system; 1 — AV.

Analysis of the azygos vein configurations indicates that the AV was found in all cases, the HV in 84.4%, and the HAV in 80% of cases. An azygos vein system consisting of 3 veins (1^{st} and 2^{nd} configurations) was observed in 71.85% of cases, of 2 veins (3^{rd} and 4^{th} configurations) in 18.75% of cases, and of 1 vein (5^{th} configuration) in 9.4% of cases.

Skeletopic analysis

In 4 configurations $(1^{st} - 4^{th})$ the AV was located on the right side (90.6%). In the 5th configuration the AV was located in the vertebral midline. The junction of the AV and superior cava vein projected mostly on Th₄ (81.25%), in 12.5% of cases it projected on Th₃, and in 6.25% of cases on Th₅. The junction of the HV and the AV was found the most frequently (35.7%) at Th₈, less frequently at Th₉ (18.7%), Th₁₀ (17.8%) and Th₇ (14.2%), and the most rarely (3.5%) at Th₅, Th₆, and Th₁₁. The junction of the HAV and the AV was most frequent at Th₇ (41.6%), less frequent at Th₆ and Th₈ (29.2% and 25%), and least frequent at Th₅ (4.2%).

DISCUSSION

Knowledge of the variability of the azygos vein system is an important anatomical signpost in radiological diagnosis (CT and MRI) and in the surgical treatment of thoracic aorta aneurysms and tumours of the posterior mediastinum [2]. In our own research the AV was constantly observed, the HV in 84.4% of cases and the HAV in 80% of cases. These results correspond to the research of Seib [9], who found that of these 3 veins, there is most variability in the HAV and the least variability in the AV. Hitherto there have been only 6 cases of absence of the AV published in anatomical-radiological literature [1, 5], the intercostal area being drained by the HV, which terminated on the left brachiocephalic vein. In all these cases the increased venous flow on the left side caused the enlargement of the left intercostal superior vein, which appears on radiological films as a small triangular "aortic nipple".

The single AV lying along the midline was observed in 9.4% of cases, and so was considerably more frequent than shown in Kadir's statistics [6].

In the findings of Grzybiak et al. [4] the HV was presented in foetuses in 60% of cases, in newborns in 70% and in adults in 90%. The HAV was presented in 50% of foetuses and newborns and in 56% of adults, considerably less frequently than observed in our study. Hyperplasia of the HV located between the aorta and the oesophagus was named the interazygos vein [2]. In Seib's material [9] this vein was observed in 3.6% of individuals.

In this study in 90.6% of cases the AV was located on the right side and the HV and the HAV were located on the left side of the vertebral midline. In the remaining cases (9.4%) the single AV lay along the midline, which does not conform to Kadir's statistics [6]. Kagami and Sakai [7] found that in the foetus the AV is located on the right side of the vertebral column (6 cases) or along the midline (4 cases), moving to the left side with age. This hypothesis would be confirmed by the fact that in their material the AV projected on the left side in 85% of adults. However, other authors [3, 8] have observed that the location of the AV along the midline is more frequent (27–96.3%) than on the right side of the vertebral column (3.7–53%).

The results of our research on the skeletopy of the azygos vein system correspond to data from literature. The termination of the AV projects on Th₄ and Th₅ [6, 7], termination of the HV projects on Th₈ [2, 6, 9] and termination of the HAV on Th₇ [6].

CONCLUSIONS

- 1. There are 5 configurations of the azygos vein system.
- 2. There is least variability in the AV and the most variability in the HAV.

- 3. In human foetuses there is a right-sided (90.6%) or median (9.4%) location of the AV.
- The termination of the AV projects most frequently on Th₄, the HV on Th₈ and the HAV on Th₇.

REFERENCES

- Arslan G, Cebuk M, Ozkaynak C, Sindel T, Lüleci E (2000) Absence of the azygos vein. J Clin Imag, 24: 157–158.
- Celik HH, Sargon MF, Aldur MM and Cumbur M (1996) An anomalous course of the interazygos vein. Surg Radiol Anat, 18: 61–62.
- Fukutome M (1951) Vv. thoracicae longitudinales observed in Japanese in Kyushu. Kumamoto Daigaku Igakubu Daini Kaibougaku Kyoshitsu Ranbun Shu, 2: 71–84.
- Grzybiak M, Szostakiewicz-Sawicka H, Treder H (1975) Remarks on pathways of venous drainage from the left upper intercostal spaces in man. Folia Morphol (Warsz.), 34: 301–314.
- Hatfield KH, Vyborny CJ, Mac Mahon H, Chessare JW (1987) Congenital absence of the azygos vein: a cause for "aortic nipple" enlargement. Am J Radiol, 149: 273–274.
- Kadir S (1991) Atlas of normal and variant angiographic anatomy. WB Saunders Company, Philadelphia, pp. 164–165
- Kagami H, Sakai H (1990) The problems in the arrangement of the azygos vein. Okajimas Folia Anat Jpn, 67: 111–114.
- Nathan H (1960) Anatomical observations on the course of the azygos vein (Vena azygos major). Thorax, 5: 229–232.
- Seib GA (1934) The azygos system of veins in American white and American negros, including observations on the inferior caval venous system. Am J Phys Anthropol, 19: 39–163.